

Case Breathless

Critical Care Ultrasound Course
Justin Bowra

Clinical scenario

- 66 year old male
- LVEF 20%
- Recent URTI
- Now breathless, creps, afebrile
- Coughing white sputum
- Cardiogenic pulmonary oedema or pneumonia?

Right chest-upper



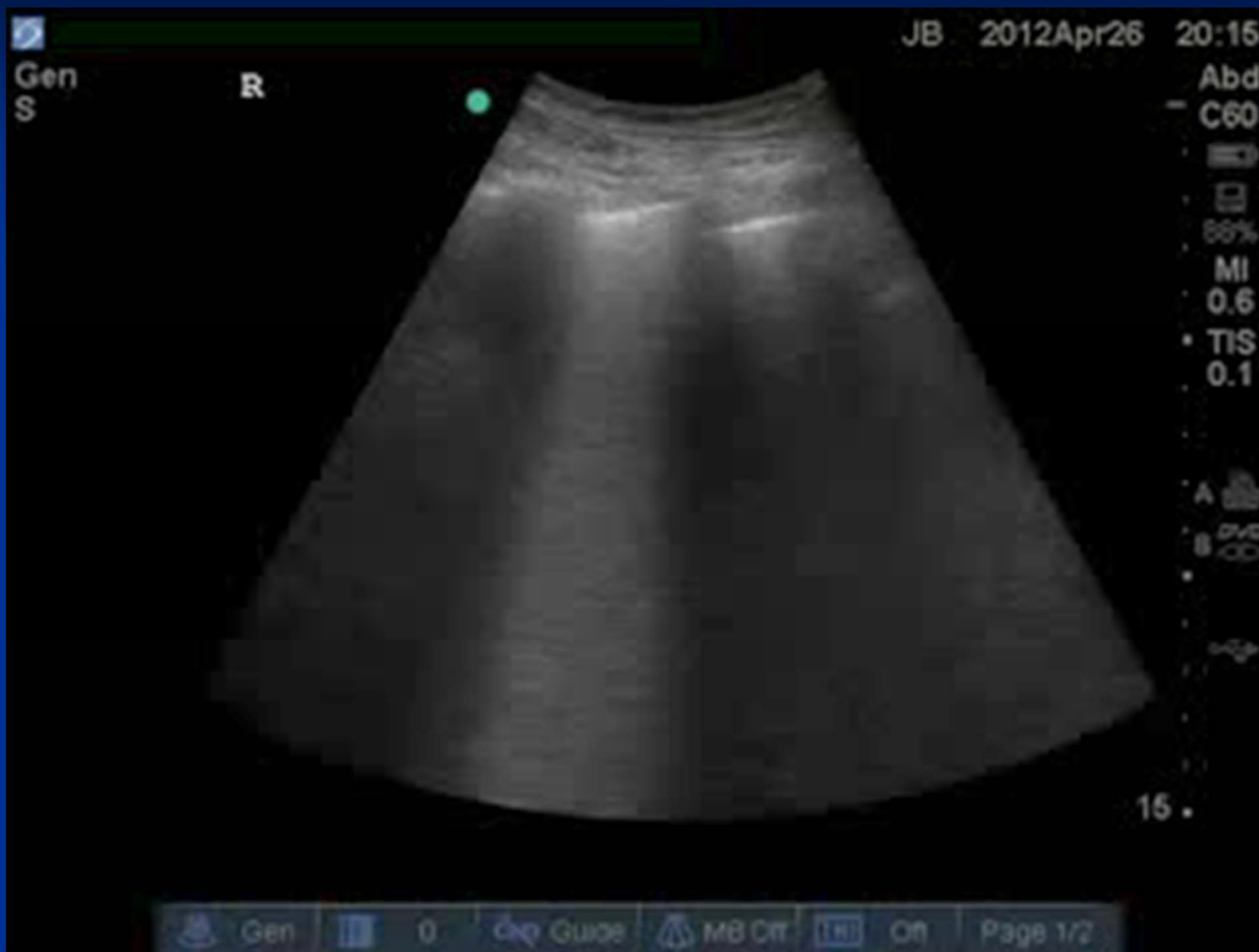

Right chest-mid



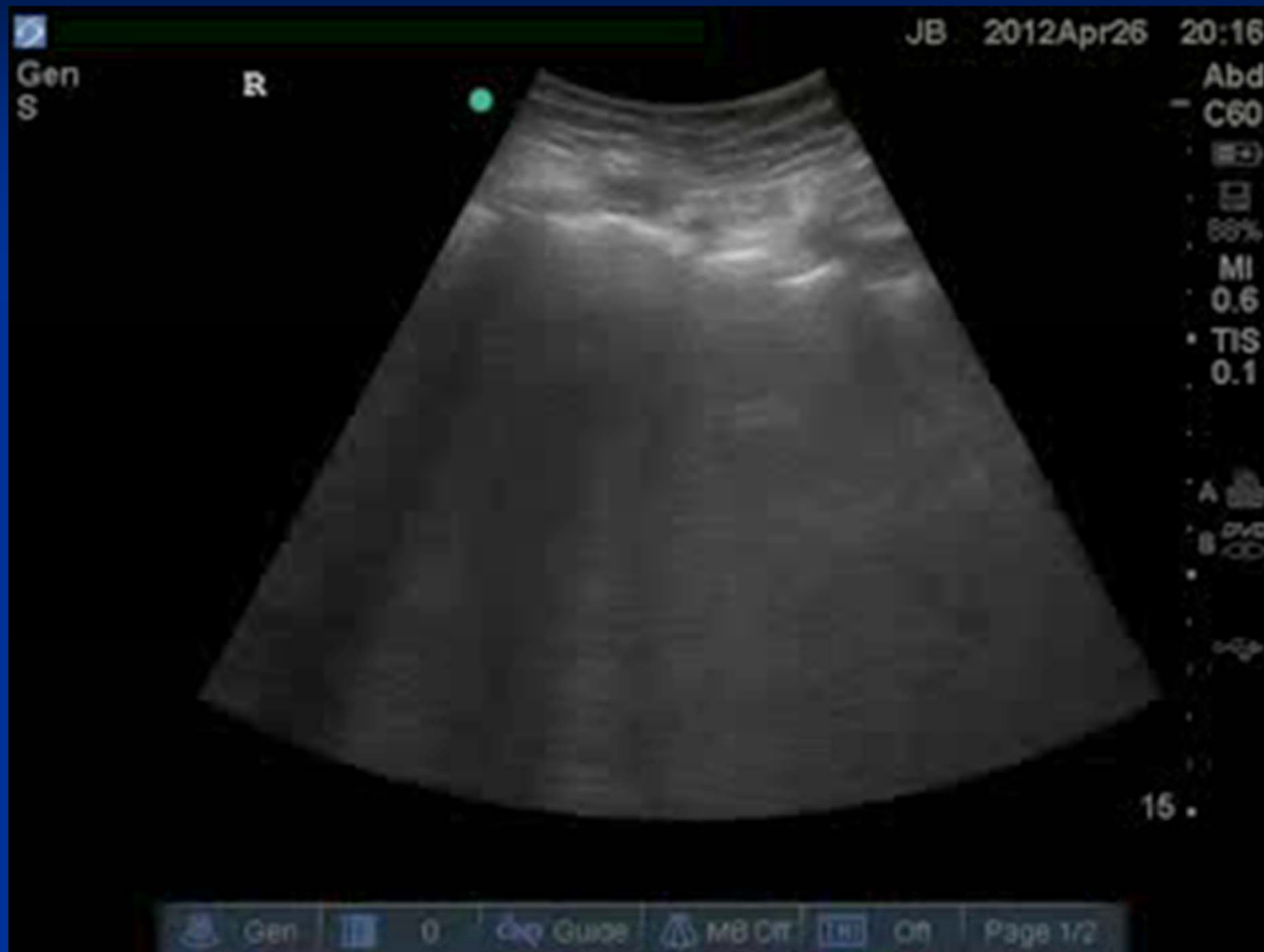

Right chest-lower



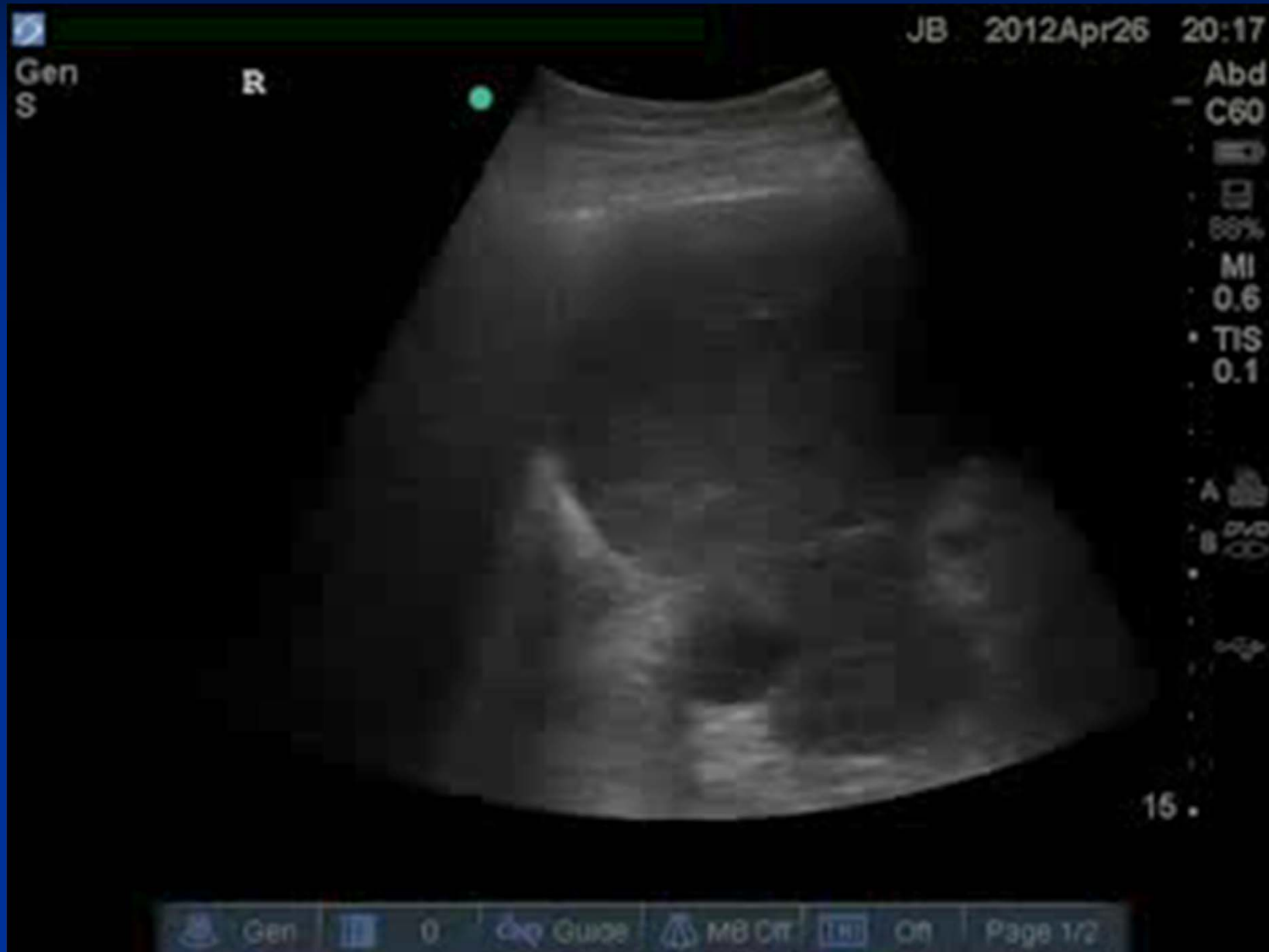

Left chest-upper



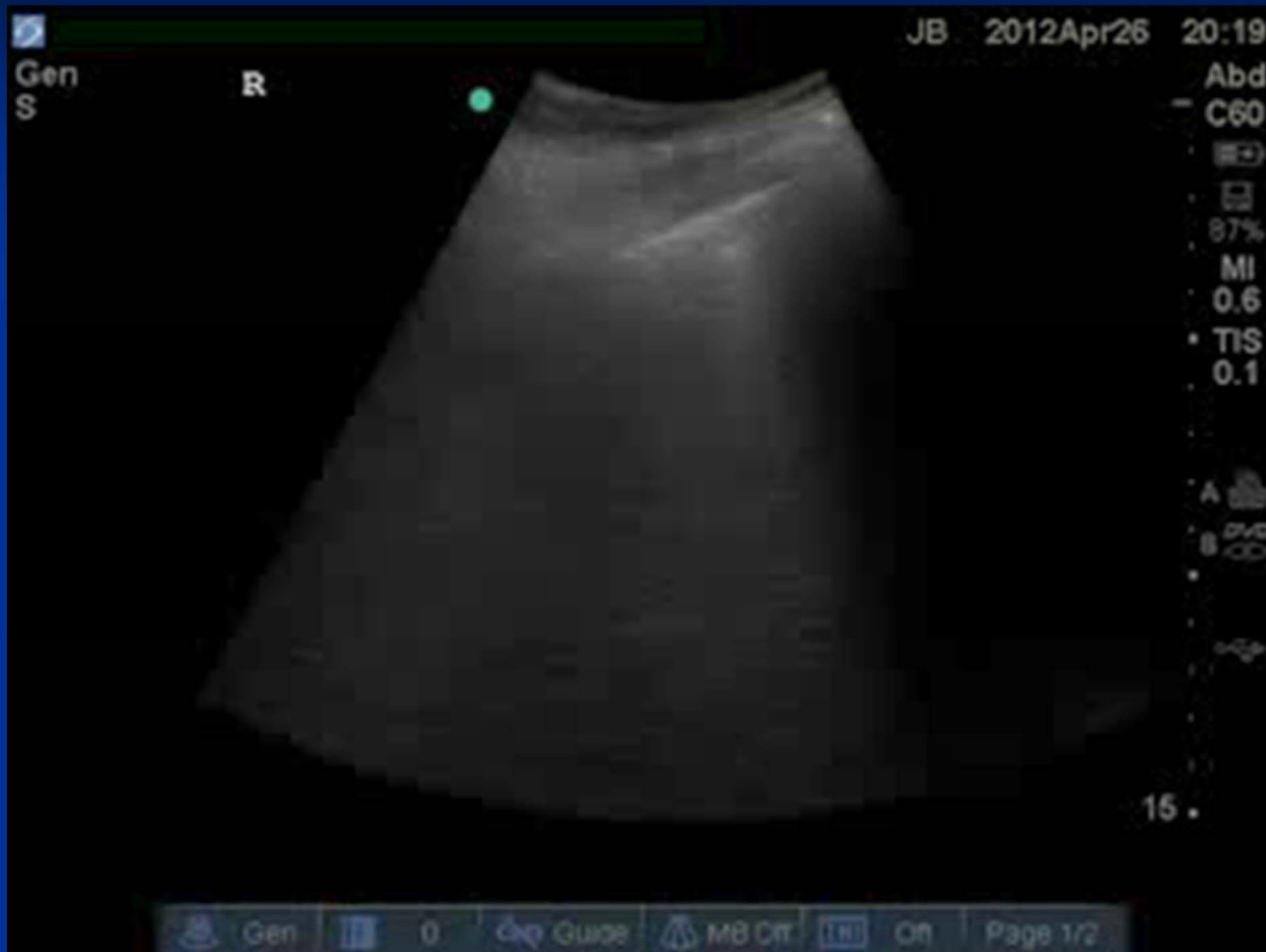

Left chest-mid



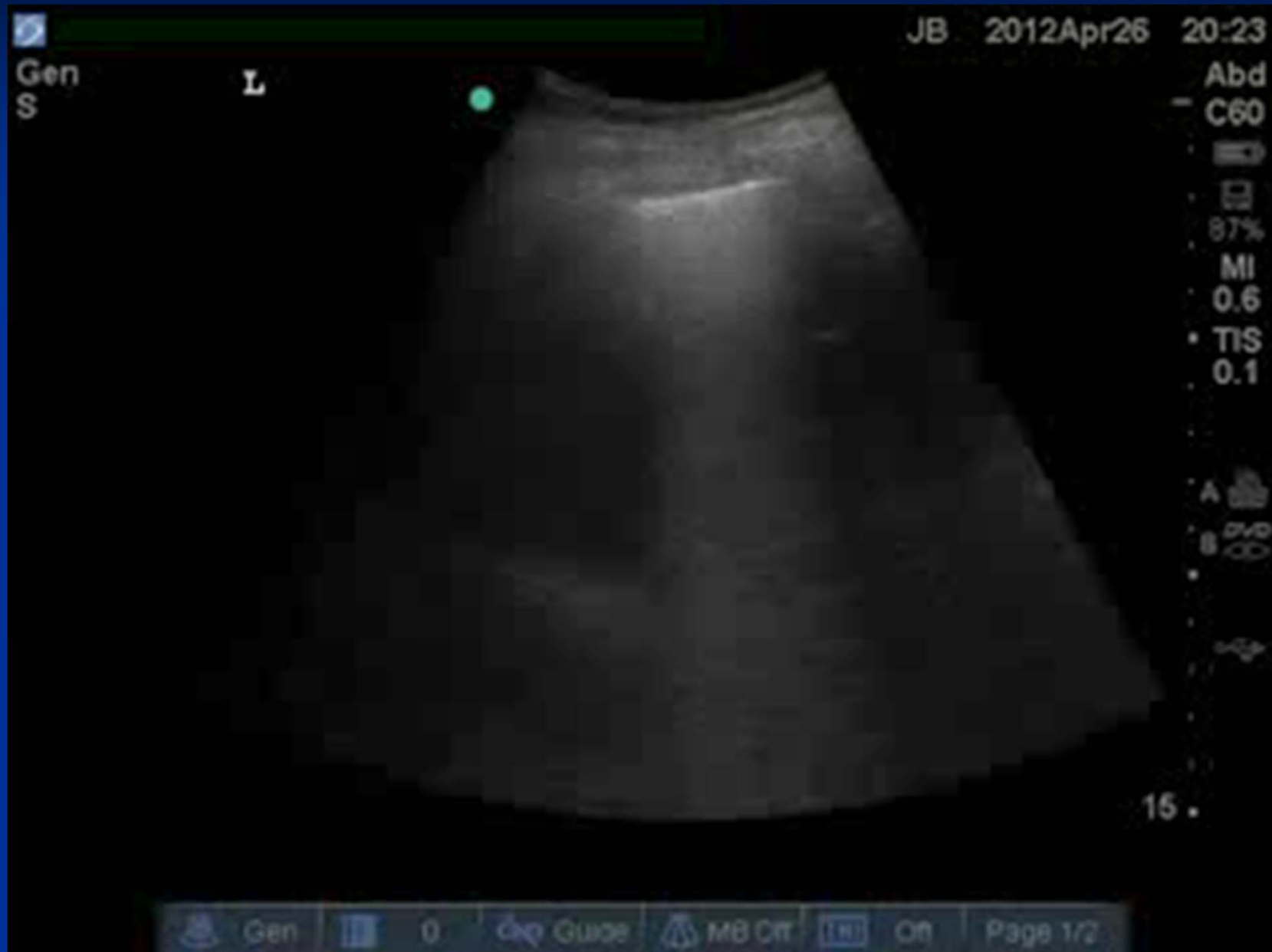

Left chest-lower



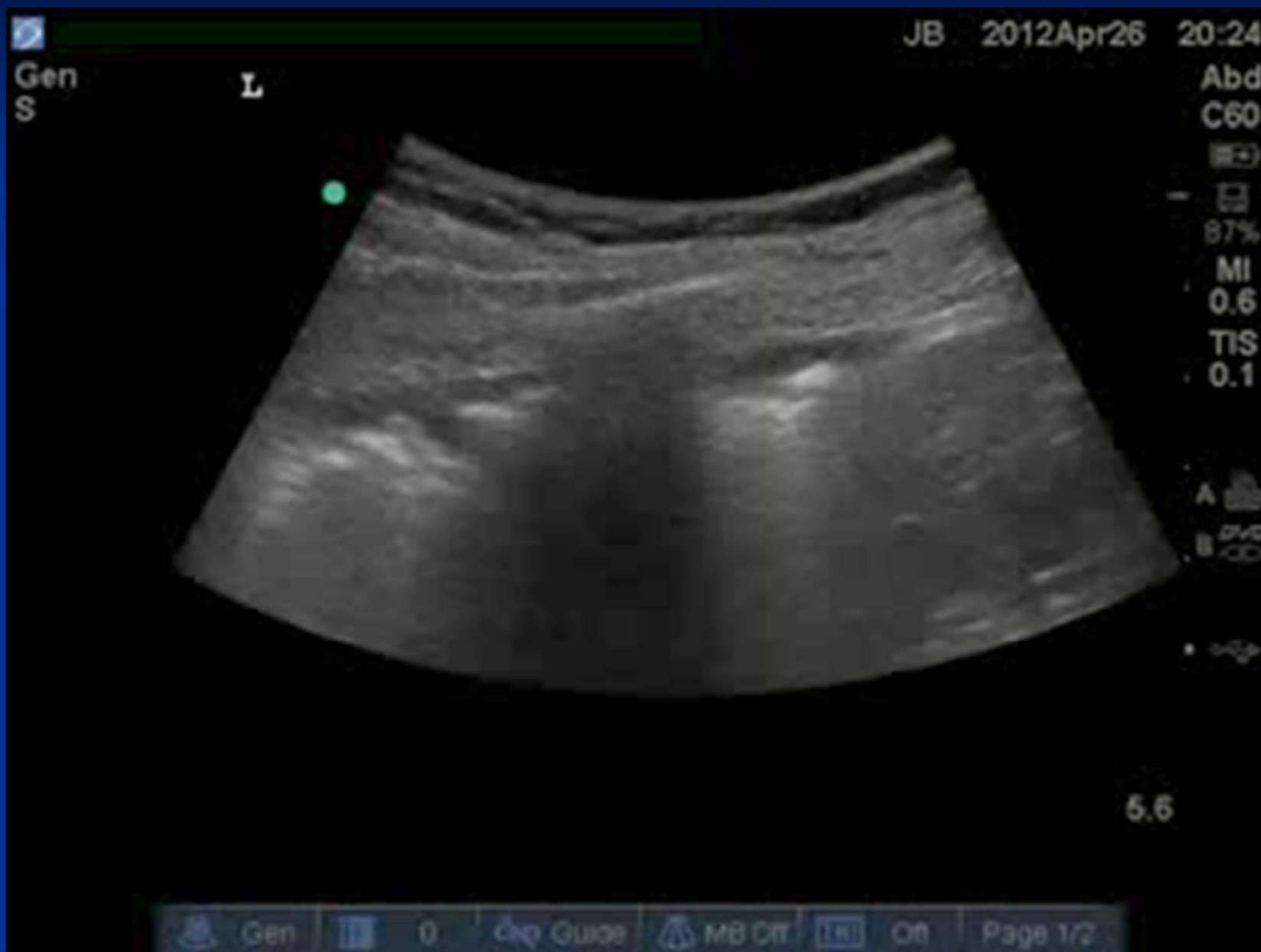

What's going on?

Diagnosis

Cardiogenic pulmonary oedema

Triggered by left lower lobe pneumonia